

Use of PELNAC® (TheraGenesis®) to Support Treatment of Transmetatarsal Amputations and Deep Wounds: A Limb Salvage Case Series

CASE STUDY

Case(s) performed by: Dr. Brian Lepow, DPM, FFPM RCPS(Glasg)

Co-author(s): Alyssa Cromer BS, Ursula Bingamon BSN RN, Rachel Goldstein MBA

INTRODUCTION

Diabetes mellitus (DM) affects approximately a half-billion people worldwide and is a major risk factor leading to peripheral arterial disease (PAD), which is a “partial or complete occlusion of the peripheral vessels of the upper and lower limbs.”^{1,2} Both DM and PAD can equally contribute to the occurrence of chronic wounds, such as diabetic foot ulcers (DFUs) and venous leg ulcers (VLUs).¹ These chronic wounds impose substantial treatment and cost burdens on global healthcare systems, representing an estimated 1 to 4% of total healthcare spending in developed countries.^{3,4} A global increase in the prevalence of diabetes in recent years has led to a marked increase in chronic wounds and their associated social, economic, and physical burdens.⁵ Annually, more than 9 million people worldwide are believed to suffer from DFUs, while in the United States alone, approximately 600,000 people experience VLUs.^{4,6,7} Patients with such chronic wounds endure pain, disability, and loss of productivity, and are at increased risk for depression, social isolation, amputation, and death.^{4,6,8} Current treatments for diabetic ulcers include wound dressing, hyperbaric oxygen, negative pressure wound therapy (NPWT), and, in advanced cases, amputation of the limb.⁹⁻¹¹ However, once amputation occurs, the patient’s life expectancy significantly decreases.¹² As such, it is imperative to have efficacious treatments for these pernicious wounds.

One treatment option, guillotine transmetatarsal amputation (gTMA), is a commonly used midfoot surgical procedure that preserves the limb in cases of severe forefoot pathologies such as DFUs.^{2,13,14} gTMA has the advantage of maintaining the biomechanics of the foot and ankle and, therefore, can provide high long-term limb salvage rates.^{2,13,14} In some cases, arterial optimization is performed in conjunction with gTMA to enable optimal blood circulation at the intended site to facilitate healing.¹⁴ Once the gTMA is completed, wound closure is then facilitated with the application of an autogenous split thickness skin graft (STSG) or another wound matrix.^{2,14,15} Although STSG is widely used with the benefits of high survival in cases of poor vascularity, some drawbacks include donor site morbidity, contraction, and appearance.^{14,15} An alternative treatment option that avoids the limitations of STSG involves the use of a bilayer wound matrix, which has demonstrated efficacy in various wound care applications.¹⁶⁻²⁰ One such bilayer wound matrix, PELNAC® (GUNZE), is a collagen-based wound dressing that consists of two layers: a porcine tendon-derived atelocollagen sponge layer and a silicone film layer. It also contains a non-adhesive gauze (TRES™) to reinforce the silicone film, and slits to aid in the drainage of exudate. The biodegradable collagen/silicone matrix provides a flexible scaffold to assist with cellular proliferation for cellular infiltration and capillary growth as demonstrated *in vitro* and *in vivo*.^{21,22}

The following case series describes the use of PELNAC to support the treatment of patients with deep wounds for limb salvage. All patients provided consent for inclusion and the use of deidentified images.

PATIENT 1

A 66-year-old African American female with a medical history of Type 2 DM, PAD venous insufficiency, and ESRD on hemodialysis, presented for gTMA as a result of a severe DFU. Prior to the procedure, she underwent vascular optimization to maintain proper blood supply and circulation. Following gTMA, PELNAC was applied to the wound along with NPWT (Figures 1A and B) and the patient underwent decolonization with daily Vashe® (Urgo Medical®, Fort Worth, TX) wet-to-dry dressing. At approximately 3 weeks postoperative, the silicone layer was removed, and the wound was managed with weekly or biweekly dressing as needed without the need for STSG. Wound closure was achieved at approximately 12 weeks postoperative without complications (Figures 1C and D).



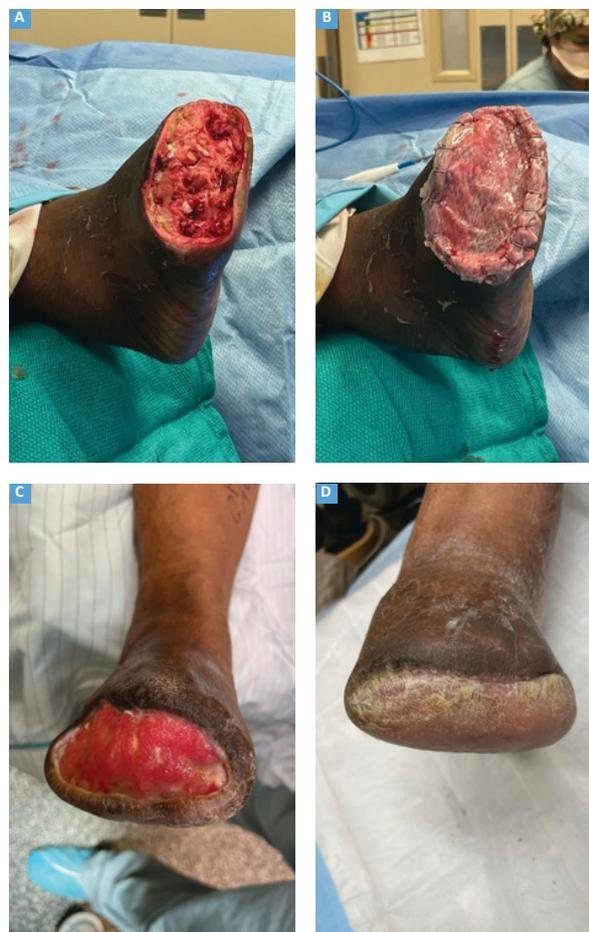

Figure 1. Representative case images of Patient 1 showing (A) intraoperative view of the gTMA and (B) application of PELNAC following gTMA. (C) Continuation of wound closure until (D) full wound closure was observed at 12 weeks postoperative. STSG was not required.

PATIENT 2

A 17-year-old Caucasian female with an elevated BMI otherwise no additional significant comorbidities presented with tissue necrosis on the dorsal side of her foot. The ulcer appeared thrombotic with no definitive diagnosis (Figure 2A). To treat the wound, the full-thickness lesion was debrided, and PELNAC was applied along with NPWT (Figure 2B). At 2 weeks postoperative, the silicone layer was removed (Figure 2C), and the wound was treated with a weekly or biweekly dressing as needed until full wound closure was achieved at 10 weeks postoperative (Figure 2D). There were no reported complications and STSG was not required.



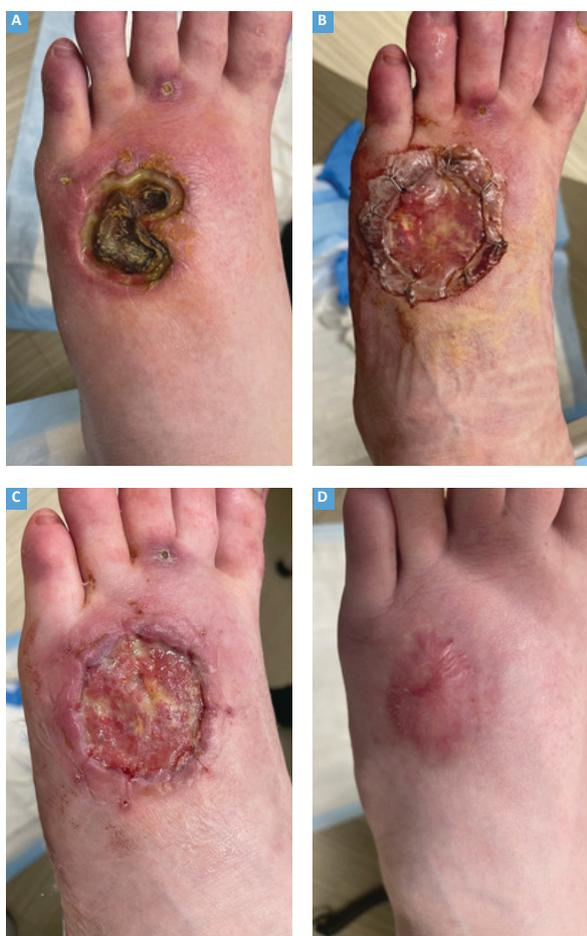

Figure 2. Representative case images of Patient 2 showing (A) wound presentation and (B) intraoperative placement of PELNAC. (C) Silicone layer removal took place at 2 weeks postoperative. (D) Full wound closure was observed at 10 weeks postoperative with standard treatment.

CASE PRESENTATION

PATIENT 3

A 65-year-old Hispanic male presented with a gangrenous forefoot. Medical history included Type 2 DM, PAD, end stage renal disease (ESRD) on hemodialysis, and hyperlipidemia (HLD). With limb preservation as the ultimate goal, the patient underwent a gTMA, followed by decolonization with daily Vashe[®] wet to dry dressing (Figure 3A). Following gTMA, the patient underwent arterial optimization to allow for proper blood circulation and PELNAC was applied to the wound along with NPWT (Figure 3B). After 3 weeks postoperative, the silicone layer was removed (Figure 3C), and the patient underwent standard treatment of weekly or biweekly dressing as needed until wound closure occurred at 12 weeks postoperative (Figure 3D; at 8 weeks postoperative. Final images not taken). Of note, the patient did not require a STSG to achieve closure and there were no reported complications.



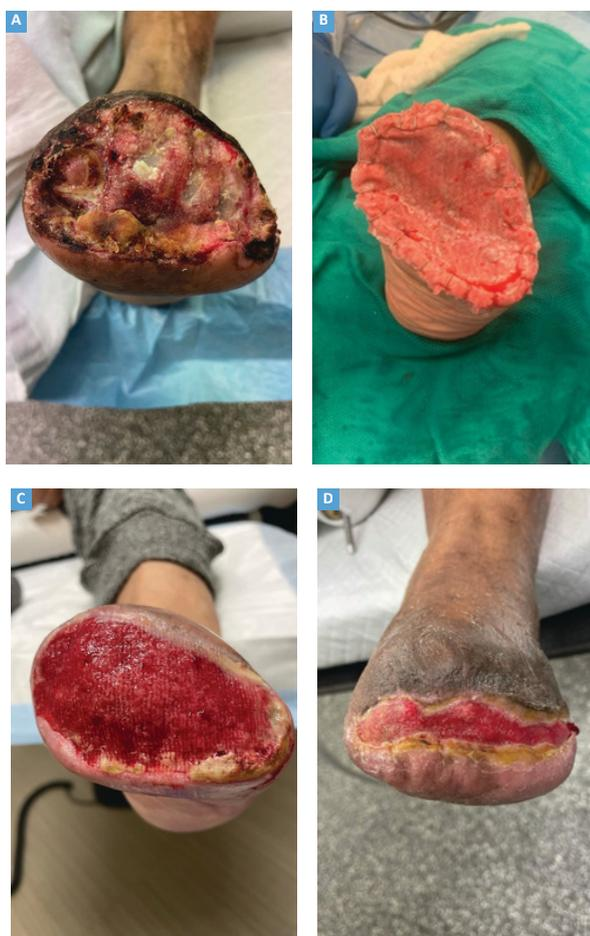

Figure 3. Patient 3 representative case images showing (A) intraoperative view of gTMA and (B) PELNAC placement. (C) Silicone layer removal occurred at 3 weeks postoperative, with (D) evidence of wound closure at 8 weeks postoperative. The wound was reported fully closed at 12 weeks (image not taken) and the patient did not require STSG.

PATIENT 4

A 58-year-old Hispanic male presented with a failed necrotic gTMA from another institution (Figure 4A). His medical history included Type 2 DM, PAD, and ESRD on hemodialysis. First, the wound was debrided, and arterial optimization was performed to allow for proper blood circulation. The patient then underwent revision of the gTMA followed by decolonization of the wound bed with a Vashe® wet-to-dry dressing. At this time, PELNAC was also applied along with NPWT (Figure 4B). At 10 days postoperative, the silicone layer was removed, and 100% granulation was observed (Figure 4C). Full wound closure occurred at 16 weeks postoperative without the need for STSG and without complications (Figure 4D at 14 weeks postoperative. Final images not taken).



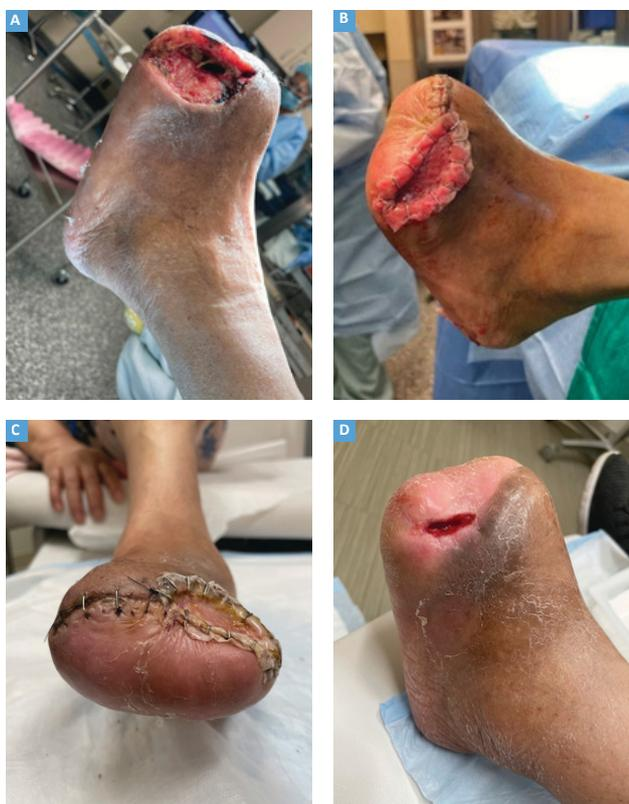

Figure 4. Representative case images of Patient 4: (A) baseline intraoperative view of a gTMA performed at another institution that required revision. (B) Following debridement, PELNAC was placed on the wound and then the patient underwent gTMA revision. (C) Silicone layer removal took place at 10 days postoperative with 100% granulation. (D) Evidence of wound closure at 14 weeks postoperative. Full wound closure reported at 16 weeks and STSG was not required (image not taken).

PATIENT 5

A 60-year-old African American male underwent an open gTMA at another institution that required revision. Since limb preservation was the goal, decolonization and arterial optimization were performed to allow for proper blood circulation prior to the gTMA revision. At the time of the revision, an application of PELNAC was placed on the wound along with NPWT (Figure 5A). Silicone layer removal occurred at 2 weeks postoperative and within 12 weeks, the wound epithelialized and achieved full closure with standard dressings (Figure 5B at 8 weeks postoperative. Final images not taken). There were no reported complications and STSG was not required.



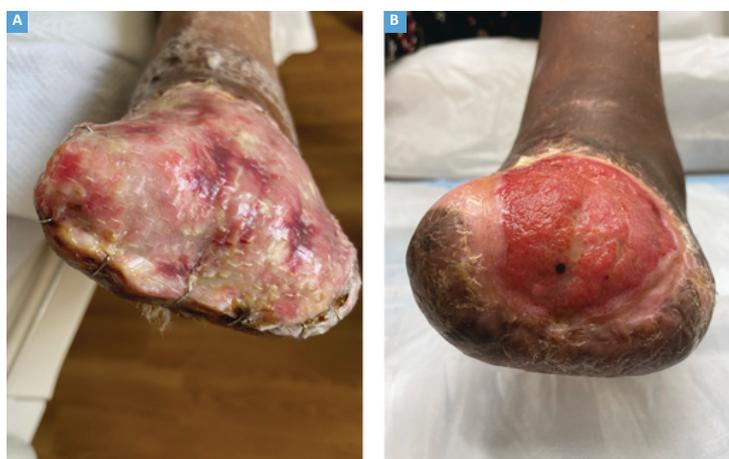

Figure 5. Patient 5 representative case images: (A) intraoperative placement of PELNAC post-gTMA and (B) evidence of wound closure at 8 weeks postoperative. Full wound closure was achieved at 12 weeks postoperative (image not taken).

SUMMARY

This case series demonstrates a novel and successful use of PELNAC for limb salvage for patients with challenging comorbidities that can impede healing. Therefore, these results support the clinical advantages of PELNAC in cases where other treatments had failed. Of note, none of the patients required STSG to achieve closure. Although a case series does not necessarily predict how PELNAC will behave in other patients, these results demonstrate versatile and successful uses of this graft to support wound closure.

REFERENCES

1. Soyoye, D. O., Abiodun, O. O., Ikem, R. T., Kolawole, B. A., & Akintomide, A. O. (2021). Diabetes and peripheral artery disease: A review. *World journal of diabetes*, 12(6), 827. doi: 10.4239/wjd.v12.i6.827
2. Sanders, E. A. (2024). Midfoot Amputations as Adjuncts to Limb Preservation. *Annals of Vascular Surgery*. <https://doi.org/10.1016/j.avsg.2023.11.059>
3. Kolluri R, Lugli M, Villalba L, et al. An estimate of the economic burden of venous leg ulcers associated with deep venous disease. *Vascular Medicine*. 2022;27(1):63-72. doi: 10.1177/1358863X211028298
4. Armstrong DG, Boulton AJM, Bus SA. Diabetic Foot Ulcers and Their Recurrence. *N Engl J Med*. 2017; 376(24):2367-2375. doi: 10.1056/NEJMra1615439
5. World Health Organization. Diabetes Fact Sheet. <https://www.who.int/news-room/fact-sheets/detail/diabetes>. Published 2022. Accessed August 2022.
6. Hobzall KB, Wukich DK. Diabetic foot infections: current concept review. *Diabet Foot Ankle*. 2012; 3. <https://doi.org/10.3402/dfa.v3i0.18409>
7. Sen CK, Gordillo GM, Roy S, et al. Human skin wounds: a major and snowballing threat to public health and the economy. *Wound Repair Regen*. 2009; 17(6):763-771. <https://doi.org/10.1111/j.1524-475X.2009.00543.x>
8. Järbrink K, Ni G, Sönnergren H, et al. The humanistic and economic burden of chronic wounds: a protocol for a systematic review. *Systematic reviews*. 2017; 6(1):1-7. <https://doi.org/10.1186/s13643-016-0400-8>
9. Dumville JC, Deshpande S, O'Meara S, et al. Foam dressings for healing diabetic foot ulcers. *Cochrane Database Syst Rev*. 2011;9:1-46. DOI: 10.1002/14651858.CD009111.pub2
10. Gupta S, Bates-Jensen B, Gabriel A, et al. Differentiating negative pressure wound therapy devices: An illustrative case series. *Wounds*. 2007;19(1):1-9. https://www.researchgate.net/publication/296614785_Differentiating_Negative_Pressure_Wound_Therapy_Devices_An_Illustrative_Case_Series
11. Zamboni WA, Wong HP, Stephenson LL, et al. Evaluation for hyperbaric oxygen for diabetic wounds: A prospective study. *Undersea Hyperb Med*. 1997;24(3):175-179 PMID: 9308140
12. Qaarie MY. Life Expectancy and Mortality After Lower Extremity Amputation: Overview and Analysis of Literature. *Cureus*. 2023 May 12;15(5):e38944. doi: 10.7759/cureus.38944
13. Coye, T., Ansert, E., Suludere, M. A., Chung, J., Kang, G. E., & Lavery, L. A. (2024). Healing rates and outcomes following closed transmetatarsal amputations: A systematic review and random effects meta-analysis of proportions. *Wound Repair and Regeneration*, 32(2), 182-191. DOI: 10.1111/wrr.13143
14. Lepow, B. D. & Garza, A. (2017) Split Thickness Skin Grafting in the Diabetic Foot. *The Diabetic Foot*. <https://podiatrym.com/pdf/2017/11/LepowGarza1117web.pdf>
15. Zhang, A. Y., & Meine, J. G. (2011). Flaps and grafts reconstruction. *Dermatologic clinics*, 29(2), 217-30 DOI: 10.1016/j.det.2011.02.008
16. Lou X, Xue H, Li G, Wang K, Zhou P, Li B, Chen J. One-stage Pelnac Reconstruction in Full-thickness Skin Defects with Bone or Tendon Exposure. *Plast Reconstr Surg Glob Open*. 2018 Mar 21;6(3):e1709. doi: 10.1097/GOX.0000000000001709
17. Nam YO, Lee JW, Koh JH, Seo DK, Oh SJ, Jang YC. Burn Management and Reconstruction Using Artificial Dermis Pelnac®. *J Korean Burn Soc* 2006;9:115-120. <http://www.kburnj.or.kr/journal/view.html?spage=115&volume=9&number=2>
18. Akita S, Tanaka K, Hirano A. Lower extremity reconstruction after necrotising fasciitis and necrotic skin lesions using a porcine-derived skin substitute. *J Plast Reconstr Aesthet Surg*. 2006;59(7):759-63. DOI: 10.1016/j.bjps.2005.11.021
19. Scuderi, N., Fioramonti, P., Fanelli, B., Fino, P., & Spalvieri, C. (2019). The use of dermal regeneration template (Pelnac®) in a complex upper limb trauma: the first Italian case report. *Eur Rev Med Pharmacol Sci*, 23(13), 5531-4. DOI: 10.26355/eurrev_201907_18285
20. Widjaja, W., Maitz, P. The use of dermal regeneration template (Pelnac®) in acute full-thickness wound closure: A case series. *Eur J Plast Surg* 2015;39:125-132. <https://doi.org/10.1007/s00238-015-1131-0>.
21. Matsuda et al. Influence of glycosaminoglycans on the collagen sponge competent of bilayer artificial skin. *Biomaterials*. 1990; 11 (5): 531. DOI: 10.1016/0142-9612(90)90113-5
22. Wosgrau AC, Jeremias Tda S, Leonardi DF, Pereima MJ, Di Giunta G, Trentin AG. Comparative experimental study of wound healing in mice: Pelnac versus Integra. *PLoS One*. 2015 Mar 23;10(3):e0120322. DOI: 10.1371/journal.pone.0120322

Please refer to your region's instructions for use for a complete list of indications, contraindications, warnings, and precautions.

PELNAC®, Marketed as TheraGenesis® in the USA, is a proprietary collagen-matrix technology developed and manufactured by GUNZE Limited

TheraGenesis® is a registered trademark of LifeNet Health, Inc.

GUNZE

Japan/Asia Pacific GUNZE MEDICAL LIMITED TOKYO OFFICE

15F, Tokyo Shiodome Bldg., 1-9-1,
Higashi Shimbashi, Minato-ku,
Tokyo 105-7315, Japan
Tel: +81-3-4485-0007
Fax: +81-3-4485-0040

Europe GUNZE INTERNATIONAL EUROPE GmbH

Oststraße 80, 40210 Düsseldorf, Germany
Tel: +49-211-3613-971
Fax: +49-211-3613-164

U.S.A. GUNZE INTERNATIONAL USA, INC.

390 Fifth Avenue, Suite 903, New York,
NY 10018, U.S.A.
Tel: +1-212-354-9060
Fax: +1-212-354-6171
inquiry_gius@gunze.co.jp
<https://gunzemedicalusa.com/>

China GUNZE MEDICAL DEVICES (SHENZHEN) LIMITED

Room 802, Kerry Centre, 2008 Renminnan Rd.,
SHENZHEN 518001 P.R. China
Tel: +86-755-8230-0553
Fax: +86-755-8230-0469